Patiente de 85 ans

KT central





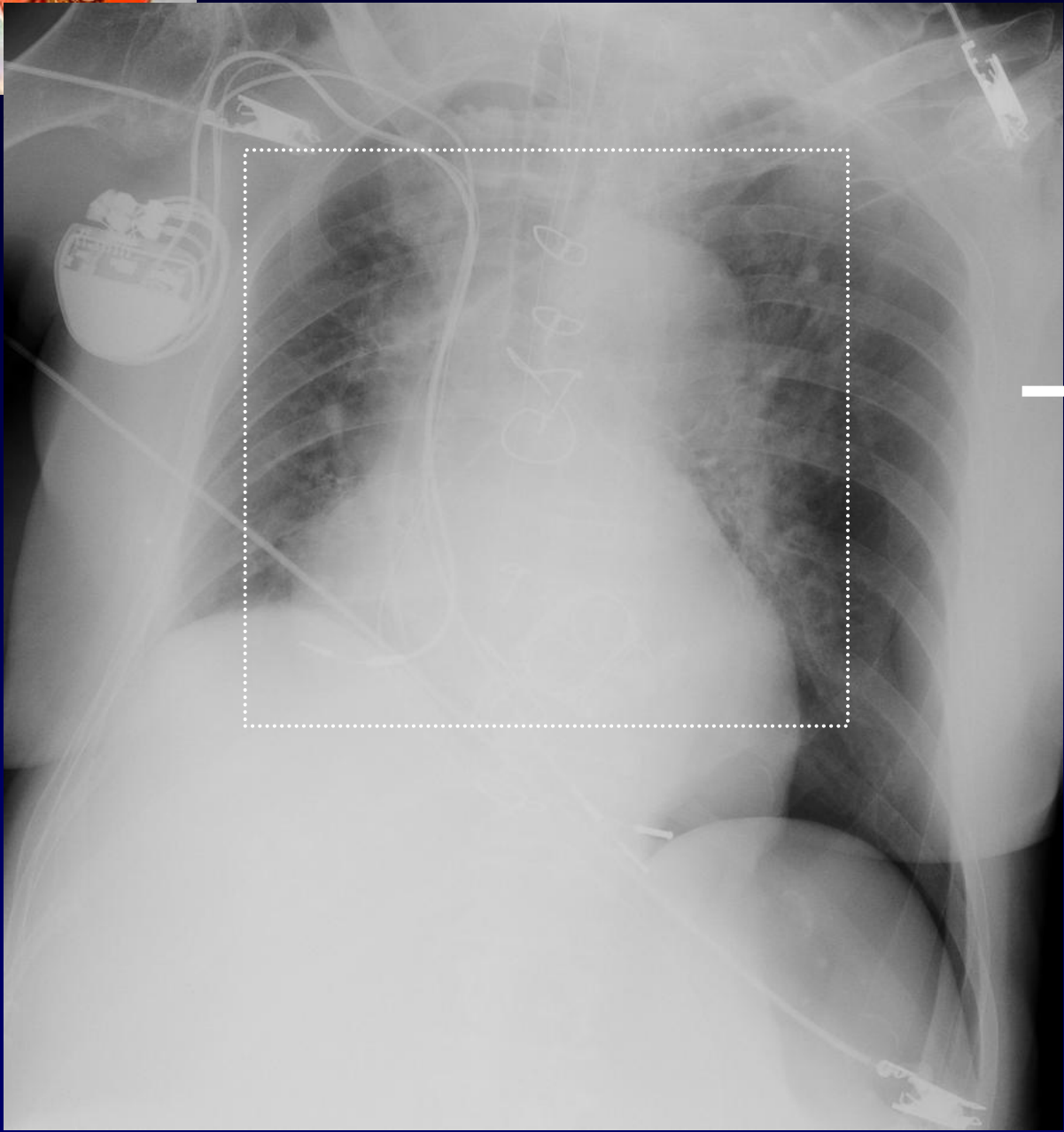

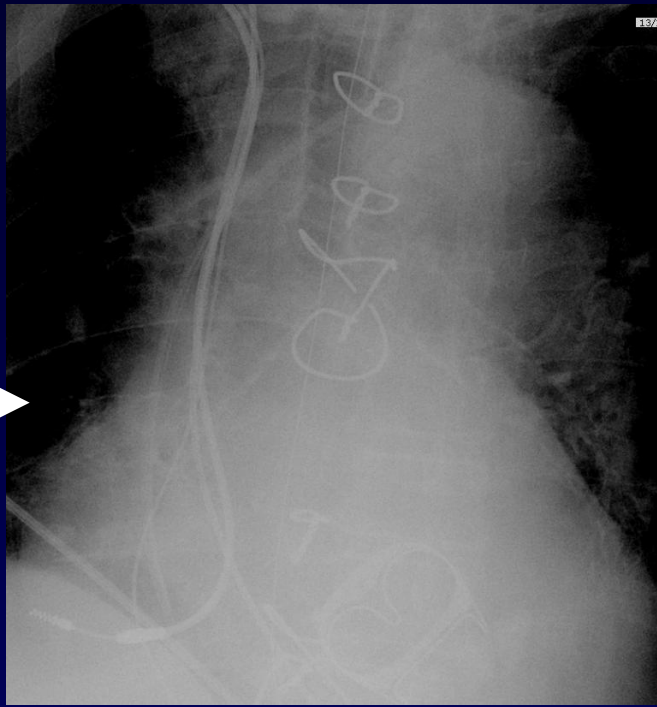

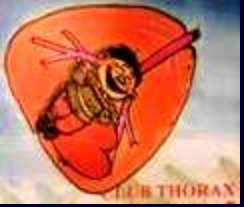

Diagnostic ?

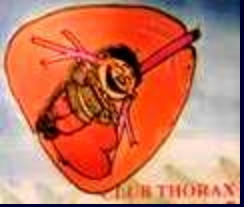

Diagnostic ?

Pneumothorax gauche

KT sous clavier gauche long







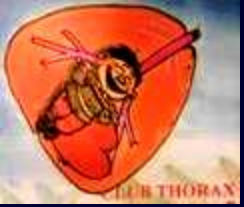

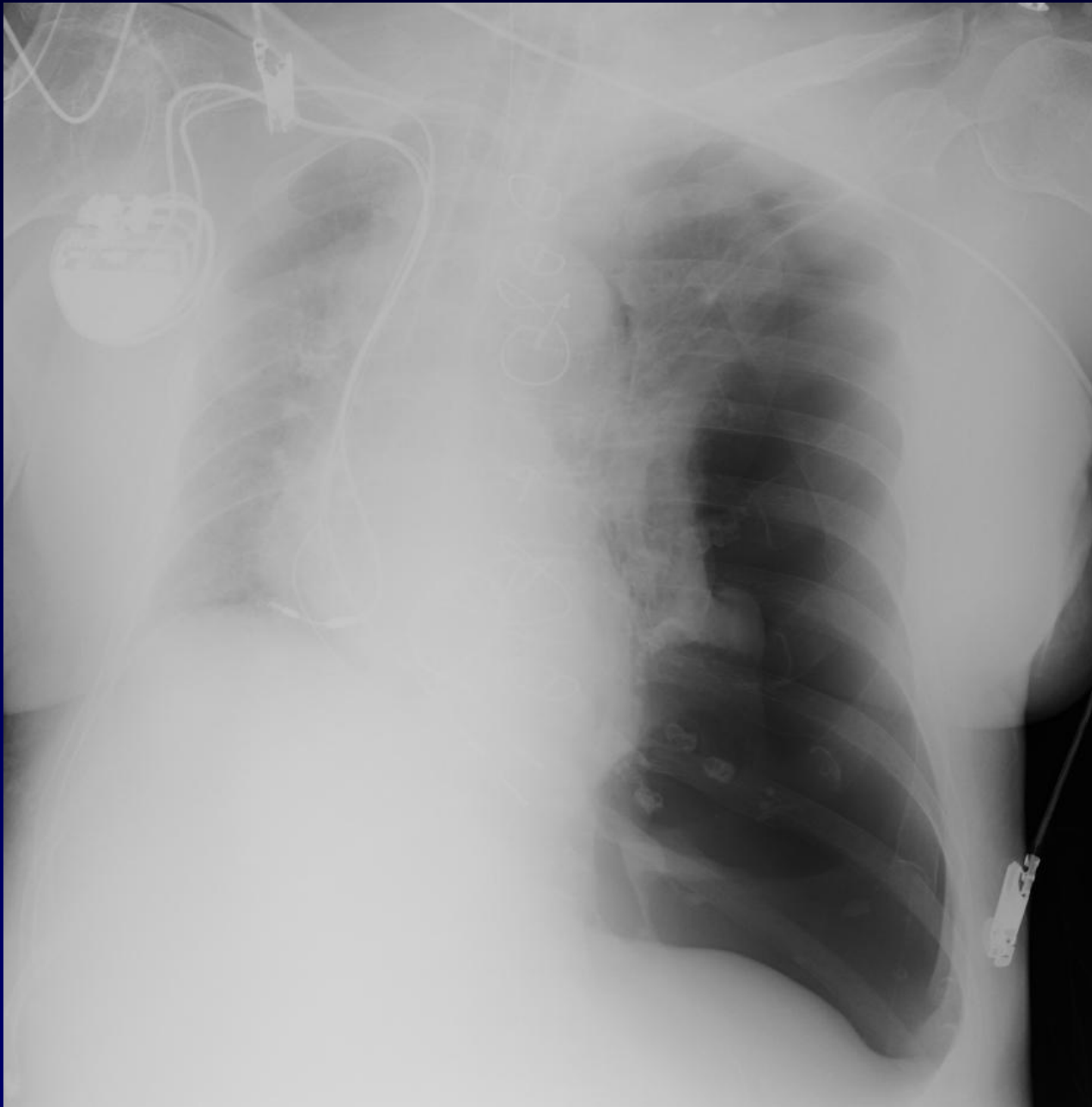

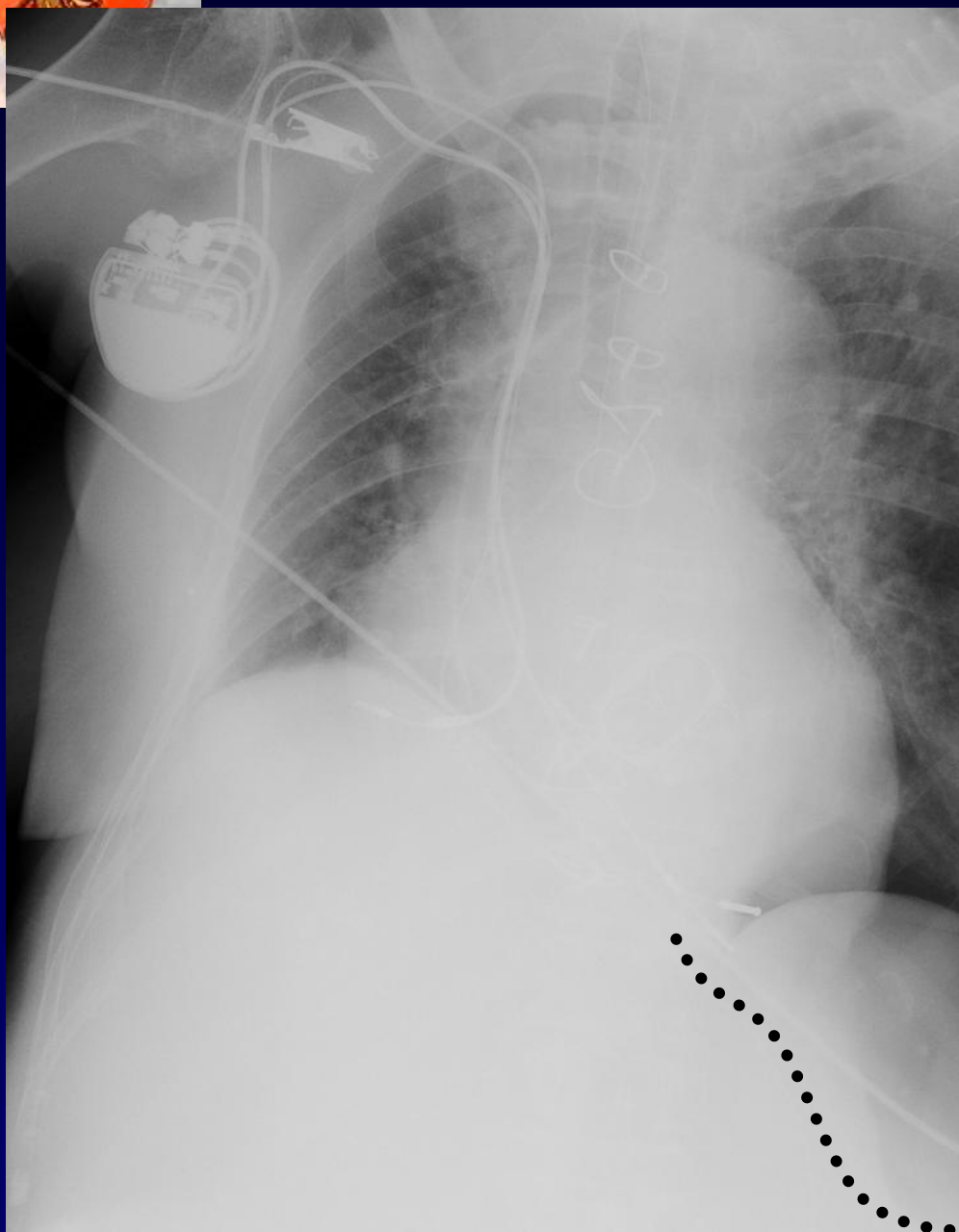

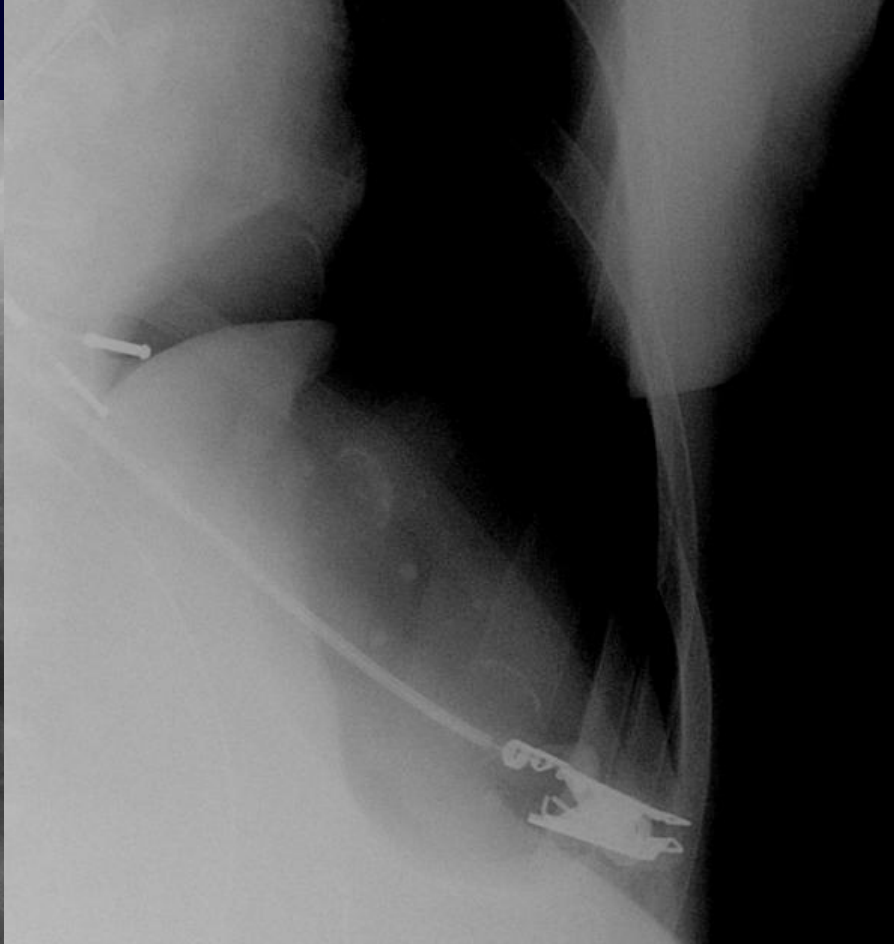

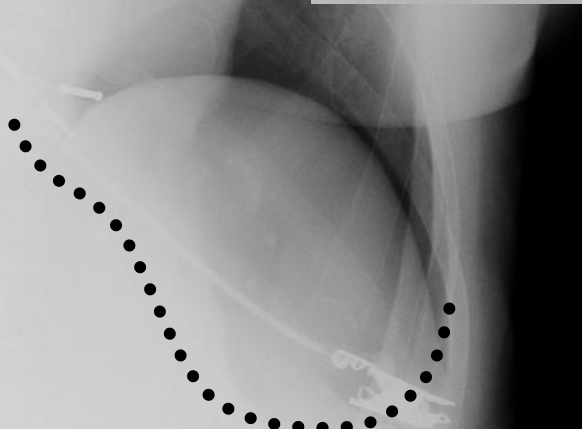

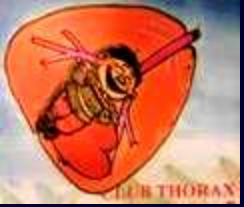

Pneumothorax :

Patient couché : bien regarder le cul de sac pleural antéro inférieur.